

APPROVED	C.A. FIG.	
BY	CLASS	SUBCLASS
DRAFTSMAN		

1/8

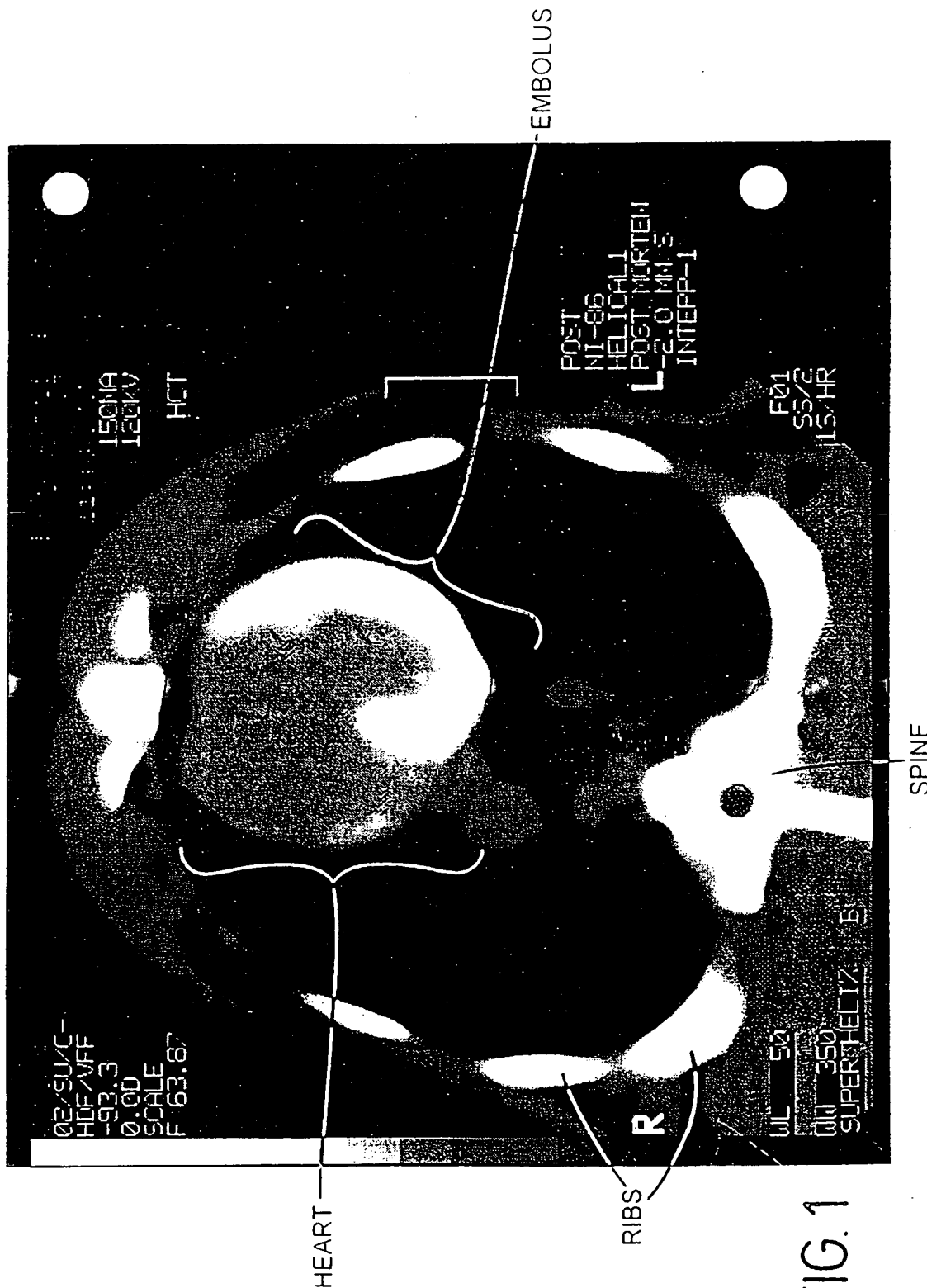

FIG. 1

2/8

APPROVED	C.G. FIG.
BY	CLASS
DRAFTSMAN	SUBCLASS

00501-00000000



LIVER EMBOLIZATION
WITH HA

FIG. 2

3/8

APPROVED	C.C. FIG.	
BY	CLASS	SUBCLASS
DRAFTSMAN		



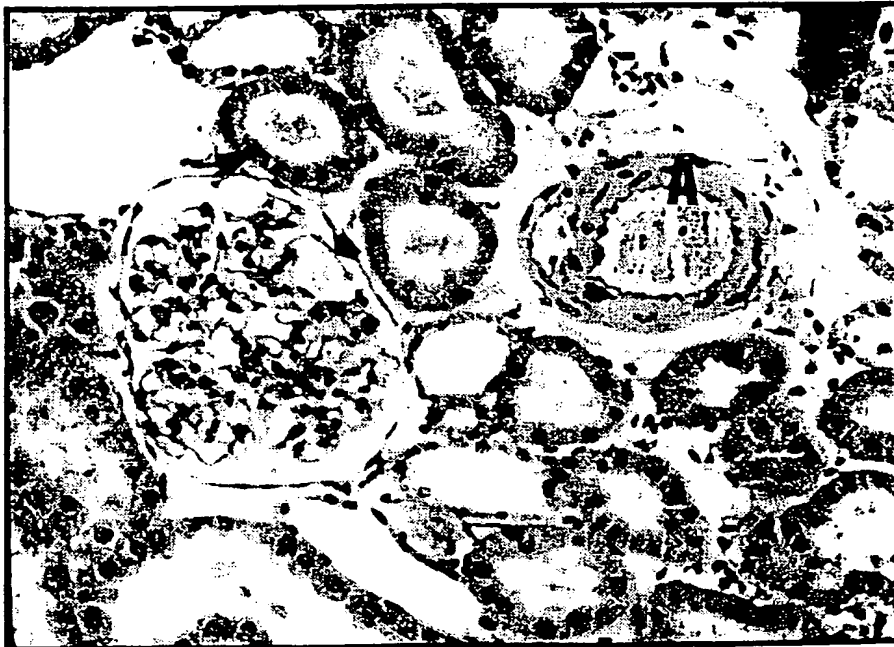

KIDNEY EMBOLIZATION
WITH HA

FIG. 3

5/8

Effective embolization of the common femoral artery of the rabbit with capillary and <.25 mm PVA particles

APPROVED	BY	DRAFTSMAN
O.G. FIG.		
CLASS / SUBCLASS		



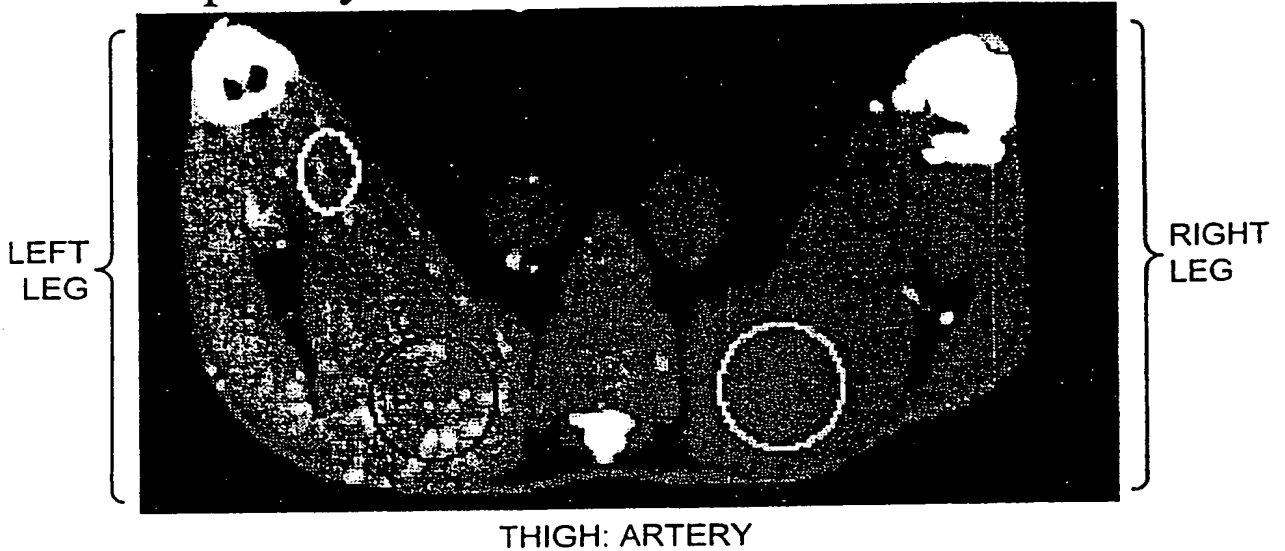

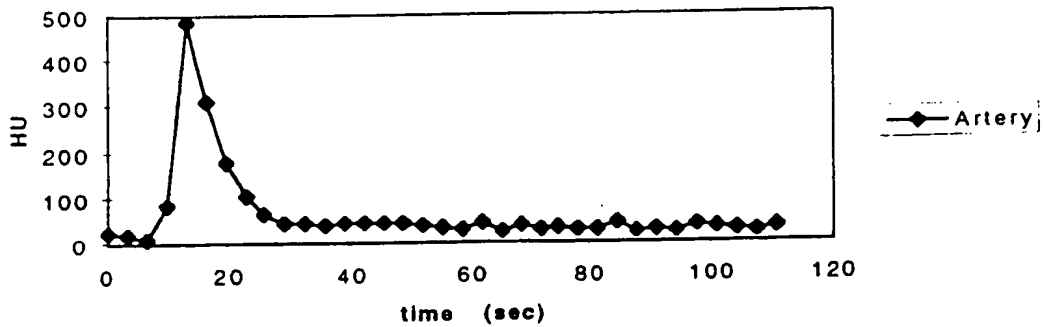

Thigh: PVA VS CAP



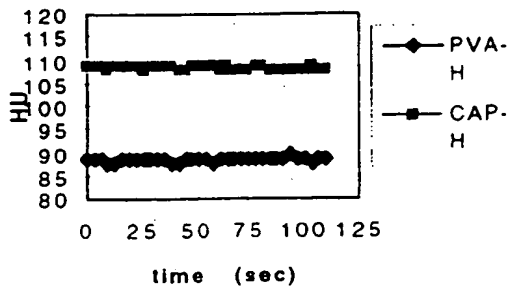

Thigh: PVA VS CAP

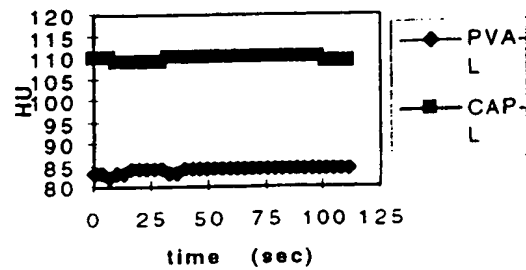

FIG. 5

APPROVED	D.D. FIG.	
BY	CLASS	SUBCLASS
DRAFTSMAN		

EMBOLECTOMY

EMBOLIZATION
RT & LT RENAL ARTERIES

FIG. 6

RENAL ARTERY

KIDNEY—
KIDNEY SHOWING
OPACIFICATION ONLY
OF RENAL ARTERY



KIDNEY SHOWING
OPACIFICATION OF
UP TO 4th LEVEL
ARTERIES

DSA



EMBOLUS:
ONLY OF ARTERY



EMBOLIZATION OF
ENTIRE KIDNEY

CT

7/8

CATHETER IN DESCENDING AORTA

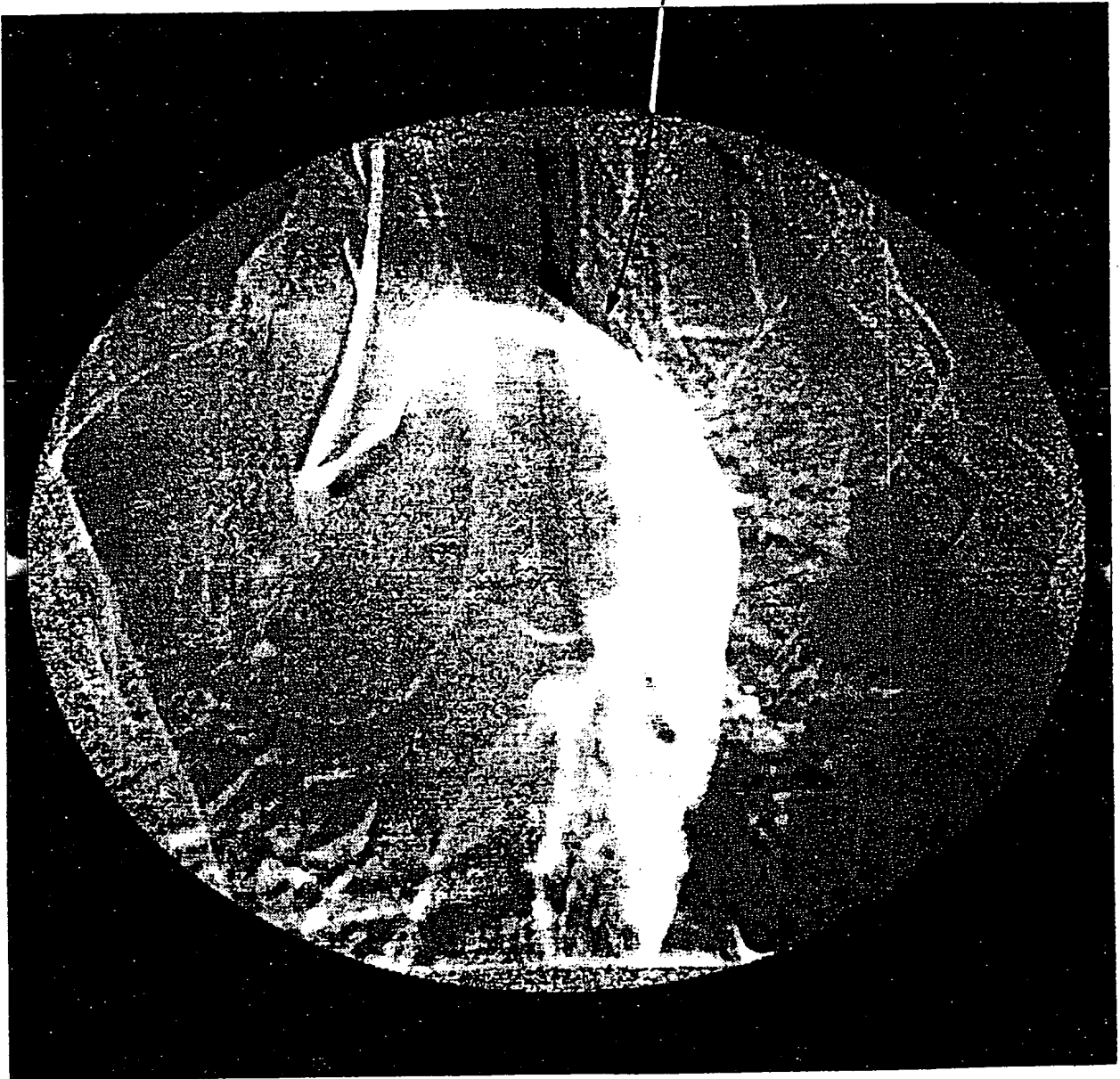

FIG. 7

O.G. FIG.	
CLASS	SUBCLASS
APPROVED	DRAFTSMAN
BY	

BRIEF DESCRIPTION

APPROVED	O.G. FIG.	
BY	CLASS	SUBCLASS
DRAFTSMAN		

[illegible]

CT SCAN



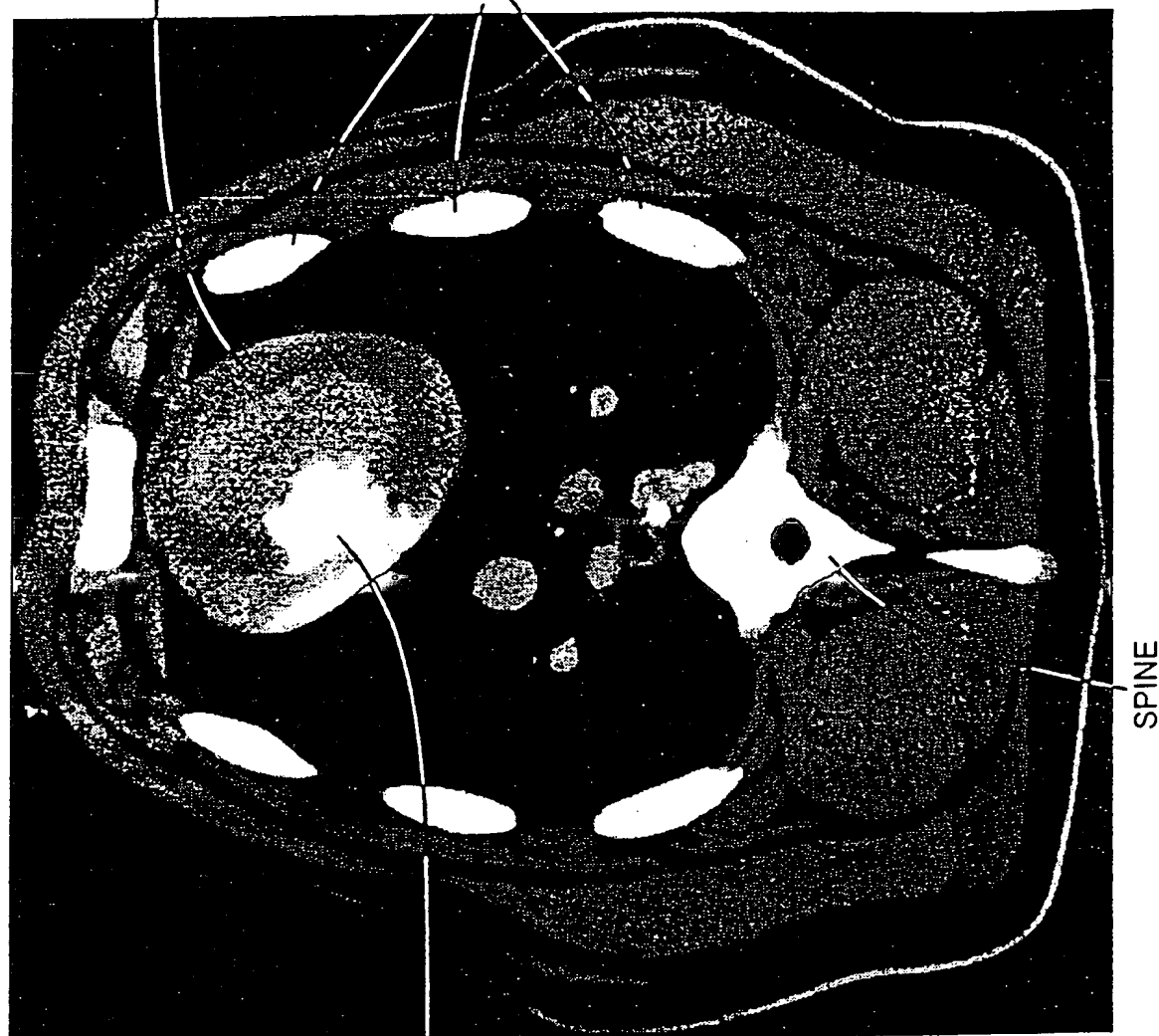

85F